

# BATINGA ANIMAL MEDICAL CENTER

CAGAYAN DE ORO CITY  
Telephone: 09061211260  
Fax:  
Website:



**Name:** ACAIN, GINGER  
**Animal:** Dog(5-15kg.)  
**Animal ID:** 20251003-171038-A9AC  
**DOB:** 05/12/2016 **Age:** 9Years  
**Gender:** Female

**Canine(5-15kg) Cardiology**  
**Exam Date:** 10/03/2025  
**Equipment Used:** Mindray Vetus 7

## Clinical Indications & Data

**Study Description:** CARDIO CHECK

**Weight:** 6.30kg **BSA:** 0.38m<sup>2</sup>

**Sterilisation:** Unknown

## Cardiology - 1 / 3 Page

|                                 | Value   | 1     | 2 | 3 | 4 | 5 | 6 | Method |
|---------------------------------|---------|-------|---|---|---|---|---|--------|
| <b>2D Measurements</b>          |         |       |   |   |   |   |   |        |
| <b>Aorta &amp; Aortic Valve</b> |         |       |   |   |   |   |   |        |
| <b>LA/Ao(2D)</b>                |         |       |   |   |   |   |   |        |
| LA Diam                         | 2.33cm  | 2.33  |   |   |   |   |   | Avg    |
| Ao Diam                         | 1.22cm  | 1.22  |   |   |   |   |   | Avg    |
| LA/Ao                           | 1.91    |       |   |   |   |   |   |        |
| <b>M Measurements</b>           |         |       |   |   |   |   |   |        |
| <b>LV</b>                       |         |       |   |   |   |   |   |        |
| IVSd                            | 0.79cm  | 0.79  |   |   |   |   |   | Avg    |
| IVSs                            | 1.18cm  | 1.18  |   |   |   |   |   | Avg    |
| LVIDd                           | 2.15cm  | 2.15  |   |   |   |   |   | Avg    |
| LVIDs                           | 0.71cm  | 0.71  |   |   |   |   |   | Avg    |
| LVIDd Index                     | 5.59    |       |   |   |   |   |   |        |
| LVIDs Index                     | 1.84    |       |   |   |   |   |   |        |
| LVPWd                           | 0.87cm  | 0.87  |   |   |   |   |   | Avg    |
| LVPWs                           | 1.21cm  | 1.21  |   |   |   |   |   | Avg    |
| IVSd/LVPWd                      | 0.91    |       |   |   |   |   |   |        |
| IVSs/LVPWs                      | 0.98    |       |   |   |   |   |   |        |
| FS                              | 67.07%  | 67.07 |   |   |   |   |   |        |
| LV Mass(Cube)                   | 33g     |       |   |   |   |   |   |        |
| LV Mass-I(Cube)                 | 86.37   |       |   |   |   |   |   |        |
| <b>Teichholz</b>                |         |       |   |   |   |   |   |        |
| EDV(Teich)                      | 15.29ml | 15.29 |   |   |   |   |   |        |
| EDV Index(Teich)                | 39.77   | 39.77 |   |   |   |   |   |        |
| ESV(Teich)                      | 0.80ml  | 0.80  |   |   |   |   |   |        |

**Name:** ACAIN,GINGER  
**Animal ID:** 20251003-171038-A9AC **DOB:** 05/12/2016 **Age:** 9Years **Gender:** Female  
**Canine(5-15kg) Cardiology**  
**Exam Date:** 10/03/2025

Cardiology - 2 / 3 Page

|                  | Value   | 1     | 2 | 3 | 4 | 5 | 6 | Method |
|------------------|---------|-------|---|---|---|---|---|--------|
| ESV Index(Teich) | 2.08    | 2.08  |   |   |   |   |   |        |
| SV(Teich)        | 14.49ml | 14.49 |   |   |   |   |   |        |
| SI(Teich)        | 37.69   | 37.69 |   |   |   |   |   |        |
| EF(Teich)        | 94.77%  | 94.77 |   |   |   |   |   |        |
| IVSNd*           | 0.46cm  |       |   |   |   |   |   |        |
| LVPWNs*          | 0.77cm  |       |   |   |   |   |   |        |
| LVIDNs*          | 0.37cm  |       |   |   |   |   |   |        |
| IVSNs*           | 0.71cm  |       |   |   |   |   |   |        |
| LVPWNd*          | 0.54cm  |       |   |   |   |   |   |        |
| LVIDNd*          | 1.19cm  |       |   |   |   |   |   |        |
| LVIDNd.*         | 1.19    |       |   |   |   |   |   |        |

Ultrasound Image

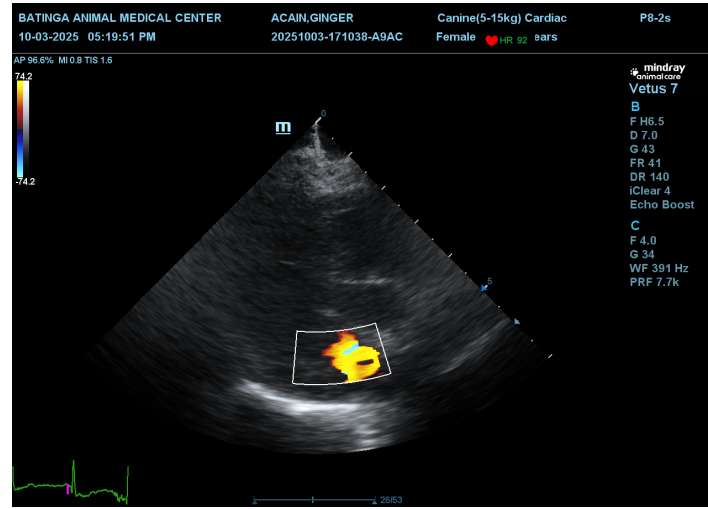

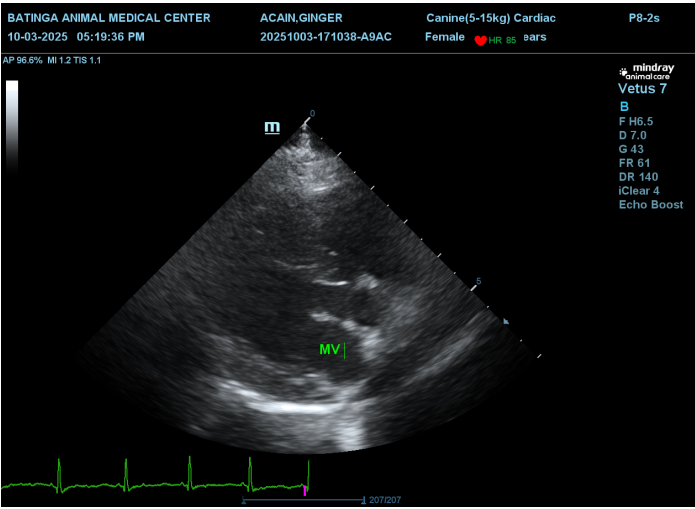

Name: ACAIN,GINGER  
Animal ID: 20251003-171038-A9AC DOB: 05/12/2016 Age: 9Years Gender: Female  
**Canine(5-15kg) Cardiology**  
Exam Date: 10/03/2025

Cardiology - 3 / 3 Page

Ultrasound Image



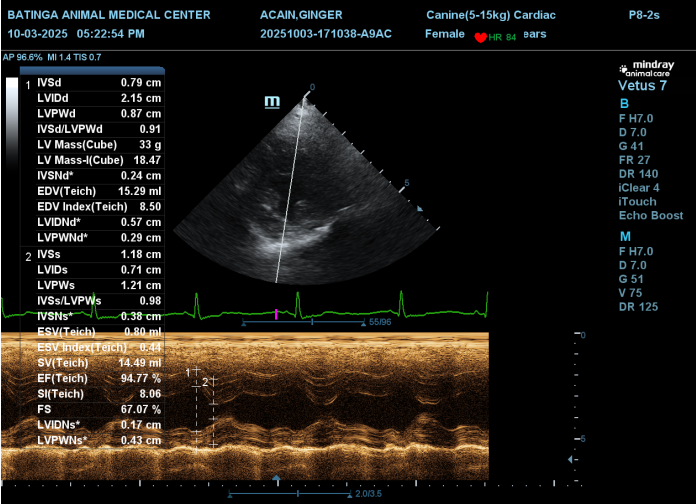

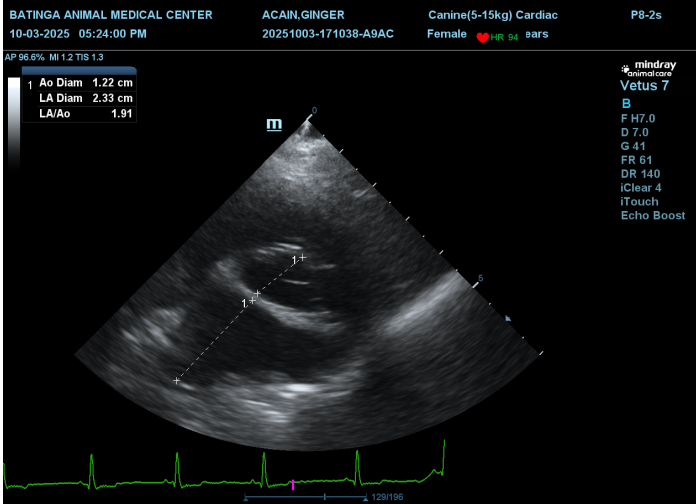

Comments:

- MILD MV REGURGITATION
- THICKENED MV
- LA/AO ELEVATED
- IVSD ELEVATED
- STAGE B2

Signature(seal): Date Signed: